Meta-Analysis of Gray Matter Anomalies in Schizophrenia: Application of Anatomic Likelihood Estimation and Network Analysis

David C. Glahn, Angela R. Laird, Ian Ellison-Wright, Sarah M. Thelen, Jennifer L. Robinson, Jack L. Lancaster, Edward Bullmore, and Peter T. Fox

Background: Although structural neuroimaging methods have been widely used to study brain morphology in schizophrenia, synthesizing this literature has been difficult. With the increasing popularity of voxel-based morphometric (VBM) methods in which group differences are reported in standardized coordinates, it is possible to apply powerful meta-analytic techniques initially designed for functional neuroimaging. In this study, we performed a voxelwise, coordinate-based meta-analysis to better conceptualize the neuroanatomic correlates of schizophrenia.

Methods: Thirty-one peer-reviewed articles, with a total of 1195 patients with schizophrenia contrasted with 1262 healthy volunteers, were included in the meta-analysis. Coordinates from each article were used to create a statistical map that estimated the likelihood of between-group gray matter density differences at every brain voxel. These results were subsequently entered into a network analysis.

Results: Patients had reduced gray matter density relative to control subjects in a distributed network of regions, including bilateral insular cortex, anterior cingulate, left parahippocampal gyrus, left middle frontal gyrus, postcentral gyrus, and thalamus. Network analysis grouped these regions into four distinct networks that potentially represent different pathologic processes. Patients had increased gray matter density in striatal regions.

Conclusions: This study expands on previous meta-analyses of the neuroanatomy of schizophrenia by elucidating a series of brain networks disrupted by the illness. Because it is possible that these networks are influenced by independent etiologic factors, this work should foster more detailed neural models of the illness and focus research designed to discover the mechanisms of gray matter reduction in schizophrenia.

Key Words: Gray matter density, meta-analysis, network analysis, schizophrenia, voxel-based morphometry

c tructural neuroimaging methods have been widely used to study brain morphology in schizophrenia, providing important information about possible pathophysiologic mechanisms of this debilitating illness. Since Johnstone and colleagues' (1) seminal findings of increased lateral ventricular size in patients with schizophrenia, more than 300 peer-reviewed articles have delineated the subtle neuroanatomic abnormalities in the illness. However, synthesizing this literature has been difficult given the variability of the patient populations studied, significant changes in imaging technologies, and inconsistencies in the image analysis methods employed between studies. Recently, a number of meta-analyses have attempted to overcome these limitations and quantify the neuroanatomic changes found in schizophrenia (2-5). Although these reviews address issues of sample selection (e.g., focusing on first episode patients; 2, 6) or variation in critical imaging parameters (e.g., computed tomography [CT] vs. magnetic resonance imaging

[MRI], slice thickness; 7), the inferences that can be drawn from these reviews are restricted by differences in the image analysis procedures applied in individual studies.

The vast majority of brain morphology studies in schizophrenia use a region of interest (ROI) approach in which specific brain regions are either manually or automatically delineated on the basis of a set of operationalized procedures (8). Although ROI-based image analysis procedures are often robust, internally consistent, and advisable in some situations, they are less than optimal when attempting to systematically review a large neuroanatomic literature. Specifically, the procedures used to define particular brain regions differ dramatically between laboratories, making direct comparisons of reported results difficult. This issue is compounded when authors use dissimilar labels to describe the same brain area (9). Moreover, many manuscripts applying ROI methods to study brain changes in schizophrenia focus on a relatively small number of hypothesized brain regions, potentially biasing results in favor of studied regions and obscuring structural differences in nonhypothesized brain regions. Together these issues significantly reduce the benefit of conducting meta-analytic reviews of ROI-based neuroanatomic studies of schizophrenia (Supplement 1).

The past decade has seen the emergence of several new computational approaches to image analysis designed specifically to overcome the difficulties with ROI-based methods (10). Spurred by advances in differential geometry, Bayesian statistics, and by improved imaging acquisition methodology, these computational neuroanatomic methods are revolutionizing our ability to study brain morphology in vivo in clinical and healthy populations (11). The most popular of these novel tools is voxel-based morphometry (VBM), a procedure that involves spatially normalizing high-resolution neuroanatomic images into

From the Department of Psychiatry (DCG, JLR), University of Texas Health Science Center, and Research Imaging Center (DCG, ARL, SMT, JLL, PTF), University of Texas Health Science Center, San Antonio, Texas; Avon and Wiltshire Mental Health Partnership NHS Trust (IE-W), Salisbury, and Department of Psychiatry (EB), University of Cambridge, Cambridge, England, United Kingdom.

Address reprint requests to David C. Glahn, Ph.D., Department of Psychiatry,
University of Texas Health Science Center San Antonio, 7703 Floyd Curl
Drive, San Antonio, Texas 78229-3900; E-mail: glahn@uthscsa.edu.

Received January 8, 2008; received March 12, 2008; accepted March 14, 2008.

a common stereotactic space and conducting a voxelwise comparison of the local concentration (probability) of gray or white matter to determine group differences on the basis of these measures (12,13). Most investigators who employ VBM methods report between group gray or white matter density differences in standardized three-dimensional (3D) coordinates.

The practice of reporting brain locations as coordinates in stereotactic space is common in the functional neuroimaging literature (14), improving the generalizability of individual experiments and fueling the development of novel meta-analytic procedures (15). One such development, activation likelihood estimation (ALE), capitalizes on the nature of voxelwise studies by pooling 3D coordinates in stereotactic space from like studies, models each coordinate as a Gaussian distribution, and provides the probability of an event occurring at each brain voxel. Probability maps are then thresholded using common imaging methodologies such as permutation tests and false discovery rate. Unlike traditional meta-analyses that merge results from multiple studies to test for significance in pooled data (16), coordinate-based ALE meta-analyses search for locations of agreement among statistically significant effects (9,17). Another significant advantage of voxel-based methods is that because every location in the brain is included in the meta-analysis, it is possible to conduct innovative network analyses that dissociate large spatially distributed networks of brain regions into smaller, more homogeneous systems or subnets (18). In the context of functional neuroimaging, these subnets represent brain regions that are putatively engaged by similar cognitive demands. In anatomic studies, subnets may represent regions that are influenced by common etiologic or environmental factors.

In this study, we conducted a voxelwise, coordinate-based meta-analysis of neuroanatomic data to describe the gray matter density changes found in schizophrenia. The study expands on Honea and colleagues' 2005 (5) tabular meta-analysis of schizophrenia VBM studies by 1) applying a fully automated coordinate-based meta-analysis method, 2) performing a network analysis to further subdivide and characterize the findings, and 3) expanding the number of included studies from 15 to 31.

Methods and Materials

Literature Search and Selection

A comprehensive search for VBM studies investigating patients with schizophrenia was carried out with PubMed. Studies were included if they 1) reported whole-brain results in stereotactic (x, y, z) coordinates, 2) included patients with schizophrenia and healthy comparison subjects, and 3) followed, in general, the VBM protocols described by Ashburner and Friston (12) or Good and colleagues (13). Studies were excluded if they only reported brain changes over time (19,20) or included only individuals at high risk for, but not actually diagnosed with, schizophrenia (21). In addition, an article investigating the effects of antipsychotic treatment on the brain morphometry in schizophrenia was excluded (22), whereas another was excluded because all patients with schizophrenia had comorbid substance use disorders (23). To minimize the possibility of nonindependent observations, when studies with overlapping samples were considered, only the article with the largest sample was included. Thus our meta-analysis included 31 peer-reviewed articles with a total of 1195 patients with schizophrenia contrasted with 1262 healthy volunteers (Table 1).

In total, these articles included 379 foci of which 315 were included in the meta-analysis statistically comparing regions

Table 1. Thirty-One Published Voxel-Based Morphometry Studies Including 1195 Patients with Schizophrenia Contrasted with 1262 Healthy Volunteers

| | Patients with | , | • | Patients > |
|------------------------------------|---------------|----------|----------|------------|
| Published Study | Schizophrenia | Subjects | Patients | Healthy |
| Ananth et al., 2002 (55) | 20 | 20 | Х | |
| Antonova et al., 2005 (56) | 45 | 45 | X | Χ |
| Bassitt <i>et al.</i> , 2007 (57) | 50 | 30 | ^ | X |
| Chua et al., 2007 (58) | 26 | 38 | Χ | Λ. |
| García-Martí | 20 | 30 | Λ. | |
| et al., 2007 (59) | 18 | 19 | Χ | |
| Giuliani <i>et al.</i> , 2005 (60) | 41 | 34 | X | Χ |
| Ha et al., 2004 (61) | 35 | 35 | X | X |
| Honea <i>et al.</i> , 2007 (62) | 169 | 212 | X | X |
| Hulshoff Pol | 109 | 212 | ^ | ^ |
| | 150 | 150 | Х | Х |
| et al., 2001 (63) | 159 | 158 | λ | Χ. |
| Jayakumar | 10 | 10 | V | |
| et al., 2005 (64) | 18 | 18 | X | |
| Job et al., 2002 (65) | 34 | 36 | X | |
| Kasparek <i>et al.</i> , 2007 (66) | 22 | 18 | X | V |
| Kawasaki <i>et al.,</i> 2004 (67) | 25 | 50 | X | Χ |
| Kawasaki <i>et al.,</i> 2007 (68) | 30 | 30 | X | |
| Kubicki <i>et al.,</i> 2002 (69) | 16 | 18 | X | ., |
| Marcelis <i>et al.</i> , 2003 (70) | 31 | 27 | Χ | X |
| McIntosh et al., 2004 (71) | 26 | 49 | | Χ |
| Moorhead | | | | |
| et al., 2004 (72) | 25 | 29 | Х | |
| Neckelmann | | | | |
| et al., 2006 (73) | 12 | 12 | Χ | |
| Ohnishi <i>et al.,</i> 2006 (74) | 47 | 76 | Χ | |
| Paillere-Martinot | | | | |
| et al., 2001 (75) | 20 | 20 | Χ | Х |
| Salgado-Pineda | | | | |
| et al., 2003 (76) | 13 | 13 | Χ | |
| Salgado-Pineda | | | | |
| et al., 2004 (77) | 14 | 14 | Χ | |
| Shapleske et al., 2002 (78) | 72 | 32 | Χ | X |
| Sigmundsson | | | | |
| et al., 2001 (79) | 27 | 27 | Χ | Χ |
| Suzuki et al., 2002 (80) | 45 | 42 | Χ | Χ |
| Whitford et al., 2005 (81) | 31 | 30 | Χ | |
| Whitford et al., 2006 (82) | 41 | 47 | Χ | Χ |
| Wilke et al., 2001 (83) | 48 | 48 | Χ | Χ |
| Wright et al., 1999 (84) | 15 | 15 | Χ | |
| Yamada et al., 2007 (85) | 20 | 20 | Χ | |
| Total | 1195 | 1262 | 29 | 15 |

where healthy subjects had significantly higher gray matter density than patients. The remaining 64 foci were included in meta-analytic procedures examining the reverse contrast (patients > healthy subjects).

Anatomical Likelihood Estimation Meta-Analysis Procedures

To meta-analyze VBM studies, the results from each individual experiment, represented as a set of coordinates in a standard stereotactic space, were combined with Anatomic Likelihood Estimation methods to identify areas of anatomy that were consistently implicated across studies. More specifically, coordinates of VBM foci were pooled to search for convergence in location via the implementation of GingerALE within the Brain-Map database system (http://brainmap.org) (17,24). Upon entry into the database, the spatial normalization template (e.g., MNI305 or ICBM152) of each article was noted, and the coordinates were automatically transformed to allow analysis using Talairach coordinates (25). Coordinates published in Montreal Neurological Institute (MNI) space were transformed to the Talairach coordinates using the icbm2tal algorithm (26), which has shown to provide improved fit over the mni2tal transform. Furthermore, coordinates from articles that employed the mni2tal transform were transformed back into MNI space and then into Talairach space via the icbm2tal algorithm. Included foci were blurred with a full width at half maximum (FWHM) of 12 mm, and the ALE statistic was computed for every voxel in the brain. Separate ALE maps were created for coordinates where healthy subjects had greater gray matter density than individuals with schizophrenia and where patients with schizophrenia had greater gray matter density than comparison subjects. Statistical significance was determined using a permutation test of randomly generated foci that was corrected for multiple comparisons. Five thousand permutations were computed using the same FWHM value (i.e., 12 mm) and the same number of foci (i.e., 315 or 64) used in computing the ALE values. The final ALE maps were thresholded at p < .01 (false discovery rate [FDR]- corrected) and clusters of less than 400 mm³ were excluded. Although this study was restricted to gray matter, thresholded ALE maps are displayed on a reference image in Talairach space (27) to facilitate interpretation.

Fractional Similarity Network Analysis (FSNA)

Neumann and colleagues (28) developed a replicator-dynamics-based method for modeling interregional connectivity to isolate cortical networks commonly engaged together across studies. However, the replicator dynamics method is limited in that only the dominant subset of nodes in a network can be identified. To model every node in a complex network, Lancaster and colleagues (18) extended Neumann's technique with a binary pattern matching algorithm, creating fractional similarity network analysis (FSNA). FSNA identifies subordinate networks within a larger network by creating a co-occurrence matrix, in which each element indicates how often a given pair of regions is coactivated in a given study (28,29).

To expand on the basic meta-analysis in this study, FSNA was performed on ALE maps. The occurrence of each of the ALE

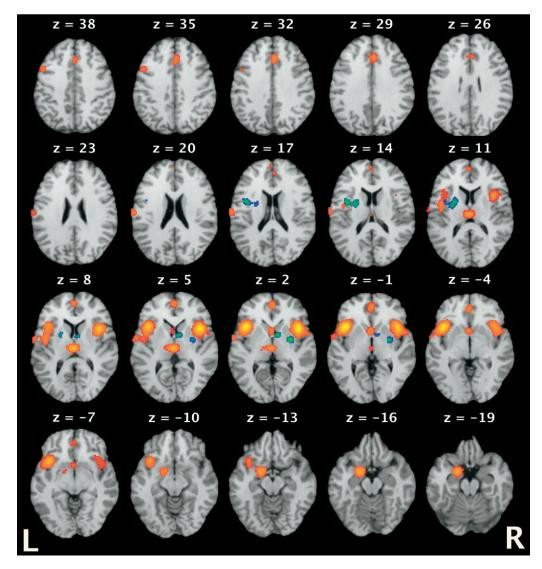

Figure 1. Results from an activation likelihood estimation meta analysis of 31 voxel-based morphometric studies investigating gray matter density changes in schizophrenia. Lighter grays represent areas of gray matter density decrease in patients with schizophrenia relative to healthy comparison subjects. Darker grays represent areas of increased gray matter density in patients with schizophrenia relative to comparison subjects.

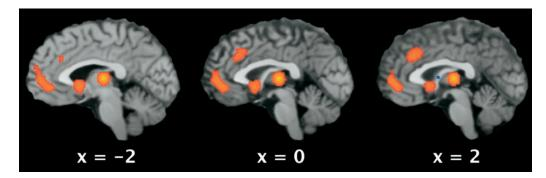

Figure 2. Three regions of anterior cinqulate gyrus were found to have lower gray matter density in schizophrenia: dorsal, ventral, and subgenual. These regions include both the cognitive and affective regions of cingulate.

nodes in the included studies was noted, and the co-occurrence matrix was computed for all nodes, in all studies. FSNA was used to determine which nodes (brain regions) in the network formed subnetworks (subnets), using the simple S1 similarity coefficient to assess pattern similarity (18). The purpose of the FSNA analysis is to provide groups of regions or subnets that show comparable patterns across studies and may be influenced by similar factors of interest, such as an etiologic mechanism or sensitivity to medication effects.

Results

Healthy Comparison Subjects > Patients with Schizophrenia

Meta-analysis results are presented in Figures 1 and 2 and Table 2. Across studies, patients with schizophrenia had reduced gray matter density compared with healthy subjects in a network of nine brain regions. The largest cluster was centered on the left insular cortex (-40, 14, 0; Brodmann area [BA] 13). This region also included the left inferior frontal gyrus (BA 47), superior temporal gyrus (BA 22 and 38), and the precentral gyrus (BA 6

A homologous, although more punctate, region was identified in right insular cortex (40, 10, 4; BA 13). This region included the inferior frontal gyrus (BA 47) but did not extend into the temporal lobe or the precentral gyrus. The third largest cluster was centered in the left parahippocampal gyrus (-18, -2, -16;

Table 2. Gray Matter Reductions in Schizophrenia Patients Relative to **Healthy Comparison Subjects**

| , , | • | | | |
|------------------------------|-----------------|------------------|--------------------------------------|----------------------|
| Brain Region | Volume (mm³) | Brodmann Area | Talairach Coordinate ^a | Maximum ALE Value |
| Left Insular Cortex | 9336 | 13 | -40, 14, 0 | .026 |
| Right Insular Cortex | 6968 | 13 | 40, 10, 4 | .026 |
| Left Parahippocampal | | | ., ., | |
| Gyrus | 2504 | 34 | -18, -2, -16 | .018 |
| Thalamus | 2296 | _ | 0, -20, 6 | .020 |
| Ventral Anterior | | | | |
| Cingulate | 1680 | 32 | 0, 48, 4 | .013 |
| Dorsal Anterior | | | | |
| Cingulate | 1400 | 32 | 4, 26, 32 | .013 |
| Subgenual Anterior | | | | |
| Cingulate | 968 | 25 | 0, 6, -2 | .012 |
| Left Postcentral Gyrus | 608 | 43 | −62, −16, 18 | .012 |
| Left Middle Frontal Gyrus | 432 | 9 | -46, 10, 36 | .011 |

ALE, activation likelihood estimation.

BA 34) and extended to include the amygdala. Three midline regions were centered on the anterior cingulate gyrus (Figure 2): one dorsal (0, 48, 4; BA 32 and 10), one ventral (4, 26, 32; BA 32 and 6), and one subgenual (0, 6, -2). A midline thalamic (0, -20, -20)6) region was also identified, which presumably indicates bilateral thalamic alterations in schizophrenia. Additionally, an area of left postcentral gyrus (-62, -16, 18; BA 43) was also designated as being distinctly different between groups. Finally, patients with schizophrenia showed consistent gray matter density reductions in left middle frontal gyrus (-46, 10, 36; BA 9), an area putatively linked to executive functioning (30,31).

Patients with Schizophrenia > Healthy Comparison Subjects

Of the 31 papers included in this review, 15 reported gray matter density increases in patients with schizophrenia relative to healthy comparison subjects (Table 1). Regions of increased gray matter density in schizophrenia were more discrete and smaller than areas of relative decrease. Across articles, three subcortical regions were consistently identified: left (volume 1248 mm³; -38, 0, 16) and right (464 mm³; 28, -6, 2) putamen (lentiform nucleus) and the right head of the caudate (424 mm³; 8, 0, 4). The left putamen cluster extended into a portion of the insula (BA 13) that is just superior to areas of relative gray matter density decrease.

Fractional Similarity Network Analysis

Given that only three regions were identified in which patients with schizophrenia had greater gray matter density than comparison subjects, this contrast was not included in network analyses. For the ALE results identifying regions of reduced gray matter density in patients compared with healthy subjects, a binary co-occurrence matrix was computed with 29 columns (input studies) and 9 rows (ALE nodes). FSNA identified four subnets indicating that regions of gray matter density reduction in schizophrenia commonly co-occur across studies (Figure 3). The largest subnet included bilateral insular regions, the left parahippocampal area, and the left postcentral gyrus. The left middle frontal gyrus and ventral anterior cingulate were grouped into the second subnet. The third included the thalamic region and the dorsal anterior cingulate. The final subnet included only the subgenual cingulate.

Discussion

We performed a voxelwide, coordinate-based meta-analytic method on results from 31 VBM studies that contrasted the gray matter density of 1195 patients with schizophrenia with 1262 healthy comparison subjects. The results indicate that patients

^aTalairach coordinate for the maximum ALF value.

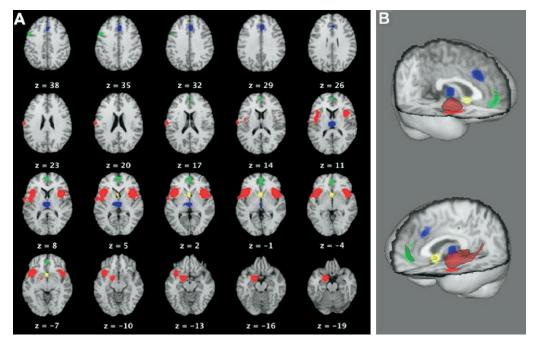

Figure 3. Fractional similarity network analysis parsed regions of gray matter density reduction in schizophrenia into four distinct subnets: bilateral insular cortex and left parahippocampal and left postcentral gyri; left middle frontal gyrus and ventral anterior cingulate; thalamus and dorsal anterior cingulate; and subgenual cingulate. **(A)** Two-dimensional views of these subnets; **(B)** three-dimensional rendering of these network components.

have reduced gray matter density relative to control subjects in a distributed network of regions, including bilateral insular cortex, anterior cingulate, left parahippocampal gyrus, middle frontal gyrus, postcentral gyrus, and thalamus. These regions were grouped into four distinct systems or subnets, each of which could reflect different aspects of the pathophysiology of schizophrenia, specific environmental influences, or factors that vary across studies. For example, grouping of gray matter density reductions in BA 9 and BA 32 may be associated with the cognitive control deficits that are putatively central to the manifestation of schizophrenia (32).

Three separate areas of the anterior cingulate gyrus were implicated in our analysis (Figure 2). These regions include both "affective" and "cognitive" portions of the anterior cingulate (33) and strengthen arguments for the importance of this gyrus in the pathology of schizophrenia (34). The network analysis placed each subregion of the anterior cingulate into separate subnets, suggesting that these regions may be influenced by different aspects of the etiology of schizophrenia or by differences in the implementations of VBM experiments (e.g., sample selection, sample size, imaging methods). Of these three regions, the subgenual finding has been reported least often. Upon closer inspection, we determined that this cluster was composed of coordinates from four separate studies and that these authors defined this location as subgenual cingulate (35), subcallosal gyrus (36,37), or left caudate (38). Although both the maximum value (0, 6, -2) and centroid (-1, 10, -6) of this cluster are within the subgenual cingulate, the actual resolution of our analysis does not allow for the level of parcellation needed to exclude definitively other proximal structures within the basal forebrain. The subgenual cingulate has been linked to mood disorders (39) and may be associated with the affective blunting commonly observed in schizophrenia (40-42).

Individuals with schizophrenia had higher gray mater density compared with control subjects in the striatum, specifically in the

left and right putamen and in the right caudate. Increased striatal gray matter density may be associated with typical (3,43) or atypical (44,45) antipsychotic usage, with at least one article reporting enlarged caudate volume occurring in patients on olanzapine treatment (46). Although it is tempting to argue that findings of increased striatal gray matter density may be secondary antipsychotic usage, several investigators have not found this association (22,47). Only large-scale randomized controlled trials with longitudinal imaging can address this issue.

Although VBM is surprisingly well adapted for coordinatebased meta-analyses, the method does have limitations that should be considered when interpreting results. VBM analyses capture similar information as traditional region of interest methods (36,48-50), but they may overrepresent group differences in areas of high anatomic variability (50,51). Furthermore, they may be biased toward detecting highly localized group differences and biased against detecting group differences when these differences are spatially complex (52). The number of subjects included in analyses could significantly influence VBM results (53). Although in our meta-analysis we did not weight studies by the number of subjects included, we did not observe an obvious relationship between the sample size and the number of anatomic regions implicated in schizophrenia, with the exception that the study with the largest sample (54) was the only experiment to nominate all of the regions identified in the meta-analysis. Finally, variation in the exact image analysis methods applied in individual articles (e.g., the size of the smoothing kernel, significance-level or thresholding scheme, method for correcting for multiple comparisons, or the application of Jacobian modulations) likely influences findings. Because there is no standard VBM method and few studies directly compare analytic approaches when investigating schizophrenia, it is difficult to determine how specific choices affect results. Such variation significantly increases the need for replication across studies and, subsequently, the need for meta-analyses.

As with any meta-analytic method, the ALE technique is limited by the detail of the primary research articles. This is most apparent when investigators report a single midline coordinate for a cluster that includes both left and right regions. For example, although the thalamic cluster reported in our analysis is represented as a single midline region, inspection of the source manuscripts indicates that reduced gray matter density was observed in both the left and right thalamus and that authors tended to report a single coordinate for these overlapping regions. An additional aspect of this meta-analytic technique is that, as with functional neuroimaging methods, the procedure through which an ALE map is thresholded is somewhat arbitrary. Here we choose a conservative threshold of p < .01 after correcting for multiple comparisons. However, if we had chosen the more liberal threshold of p < .05, our results would have been similar to those reported with the exception of two additional brain areas: a right parahippocampal gyrus region (including amygdala) and a right middle frontal gyrus region (BA 9 and 8). Both of these regions are similar to, but smaller, than left hemisphere clusters that survived the more stringent thresholding. Thus, although our findings could support a left hemisphere model of schizophrenia, this interpretation may simply result from our choice of threshold rather than a true biological effect.

Although the application of brain function-location metaanalysis to anatomic rather than functional neuroimaging data is novel, the procedures are identical, and the conceptualization of results is straightforward. The use of voxelwise ALE methods in our study succinctly describes gray matter density changes in schizophrenia and may foster more detailed neural models of illness. Although it is unknown whether reduced gray matter density across the implicated regions leads to the cognitive fractionation and psychotic symptoms that characterize schizophrenia, the current review should help to focus neuroanatomic models of the illness.

This work was supported by the Human Brain Project of the National Institute of Mental Health (Grant No. R01-MH074457-

Dr. Bullmore is head of the GlaxoSmithKline Clinical Unit at Cambridge. None of the other authors reported any biomedical financial interests or potential conflicts of interest.

Supplementary material cited in this article is available online.

- 1. Johnstone EC, Crow TJ, Frith CD, Husband J, Kreel L (1976): Cerebral ventricular size and cognitive impairment in chronic schizophrenia. Lancet 2:924-926.
- 2. Steen RG, Mull C, McClure R, Hamer RM, Lieberman JA (2006): Brain volume in first-episode schizophrenia: Systematic review and metaanalysis of magnetic resonance imaging studies. Br J Psychiatry 188:
- 3. Wright IC, Rabe-Hesketh S, Woodruff PW, David AS, Murray RM, Bullmore ET (2000): Meta-analysis of regional brain volumes in schizophrenia. Am J Psychiatry 157:16-25.
- 4. Nelson MD, Saykin AJ, Flashman LA, Riordan HJ (1998): Hippocampal volume reduction in schizophrenia as assessed by magnetic resonance imaging: A meta-analytic study. Arch Gen Psychiatry 55:433-440.
- 5. Honea R, Crow TJ, Passingham D, Mackay CE (2005): Regional deficits in brain volume in schizophrenia: A meta-analysis of voxel-based morphometry studies. Am J Psychiatry 162:2233-2245.
- 6. Vita A, De Peri L, Silenzi C, Dieci M (2006): Brain morphology in firstepisode schizophrenia: A meta-analysis of quantitative magnetic resonance imaging studies. Schizophr Res 82:75-88.

- 7. Davidson LL, Heinrichs RW (2003): Quantification of frontal and temporal lobe brain-imaging findings in schizophrenia: A meta-analysis. Psychiatry Res 122:69-87.
- 8. Baare WF, van Oel CJ, Hulshoff Pol HE, Schnack HG, Durston S, Sitskoorn MM, et al. (2001): Volumes of brain structures in twins discordant for schizophrenia. Arch Gen Psychiatry 58:33-40.
- 9. Laird AR, McMillan KM, Lancaster JL, Kochunov P, Turkeltaub PE, Pardo JV, et al. (2005): A comparison of label-based review and ALE metaanalysis in the Stroop task. Hum Brain Mapp 25:6-21.
- 10. Ashburner J, Csernansky JG, Davatzikos C, Fox NC, Frisoni GB, Thompson PM (2003): Computer-assisted imaging to assess brain structure in healthy and diseased brains. Lancet Neurol 2:79-88.
- 11. Toga AW, Thompson PM, Mori S, Amunts K, Zilles K (2006): Towards multimodal atlases of the human brain. Nat Rev Neurosci 7:952-966.
- 12. Ashburner J, Friston KJ (2000): Voxel-based morphometry—the methods. Neuroimage 11:805-821.
- 13. Good CD, Johnsrude IS, Ashburner J, Henson RN, Friston KJ, Frackowiak RS (2001): A voxel-based morphometric study of ageing in 465 normal adult human brains. Neuroimage 14:21-36.
- 14. Fox PT, Parsons LM, Lancaster JL (1998): Beyond the single study: Function/location metanalysis in cognitive neuroimaging. Curr Opin Neurobiol 8:178-187.
- 15. Turkeltaub PE, Eden GF, Jones KM, Zeffiro TA (2002): Meta-analysis of the functional neuroanatomy of single-word reading: Method and validation. Neuroimage 16:765-780.
- 16. Mosteller F, Colditz GA (1996): Understanding research synthesis (metaanalysis). Annu Rev Public Health 17:1-23.
- 17. Laird AR, Fox PM, Price CJ, Glahn DC, Uecker AM, Lancaster JL, et al. (2005): ALE meta-analysis: Controlling the false discovery rate and performing statistical contrasts. Hum Brain Mapp 25:155-164.
- 18. Lancaster JL, Laird AR, Fox PM, Glahn DE, Fox PT (2005): Automated analysis of meta-analysis networks. Hum Brain Mapp 25:174-184.
- 19. Job DE, Whalley HC, Johnstone EC, Lawrie SM (2005): Grey matter changes over time in high risk subjects developing schizophrenia. Neuroimage 25:1023-1030.
- 20. van Haren NE, Hulshoff Pol HE, Schnack HG, Cahn W, Mandl RC, Collins DL, et al. (2007): Focal gray matter changes in schizophrenia across the course of the illness: A 5-year follow-up study. Neuropsychopharmacology 32:2057-2066.
- 21. Job DE, Whalley HC, McConnell S, Glabus M, Johnstone EC, Lawrie SM (2003): Voxel-based morphometry of grey matter densities in subjects at high risk of schizophrenia. Schizophr Res 64:1-13.
- 22. McClure RK, Phillips I, Jazayerli R, Barnett A, Coppola R, Weinberger DR (2006): Regional change in brain morphometry in schizophrenia associated with antipsychotic treatment. Psychiatry Res 148:121-132.
- 23. Potvin S, Mancini-Marie A, Fahim C, Mensour B, Levesque J, Karama S, et al. (2007): Increased striatal gray matter densities in patients with schizophrenia and substance use disorder: A voxel-based morphometry study. Psychiatry Res 154:275–279.
- 24. Fox PT, Lancaster JL (2002): Opinion: Mapping context and content: The BrainMap model. Nat Rev Neurosci 3:319-321.
- 25. Talairach J, Tournoux P (1988): Co-planar Stereotaxic Atlas of the Human Brain 3-Dimensional Proportional System: An Approach to Cerebral Imaging. New York: Thieme Medical Publishers.
- 26. Lancaster JL, Tordesillas-Gutierrez D, Martinez M, Salinas F, Evans A, Zilles K, et al. (2007): Bias between MNI and Talairach coordinates analyzed using the ICBM-152 brain template. Hum Brain Mapp 28:1194-1205.
- 27. Kochunov P, Lancaster J, Thompson P, Toga AW, Brewer P, Hardies J, et al. (2002): An optimized individual target brain in the Talairach coordinate system. Neuroimage 17:922-927.
- 28. Neumann J, Lohmann G, Derrfuss J, von Cramon DY (2005): The metaanalysis of functional imaging data using replicator dynamics. Hum Brain Mapp 25:165-173.
- Bomze IR, Pelillo M, Stix V (2000): Approximating the maximum weight clique using replicator dynamics. IEEE Trans Neural Netw 11:1228 – 1241.
- 30. Selemon LD, Mrzljak J, Kleinman JE, Herman MM, Goldman-Rakic PS (2003): Regional specificity in the neuropathologic substrates of schizophrenia: A morphometric analysis of Broca's area 44 and area 9. Arch Gen Psychiatry 60:69-77.
- 31. D'Esposito M, Detre JA, Alsop DC, Shin RK, Atlas S, Grossman M (1995): The neural basis of the central executive system of working memory. Nature 378:279-281.

- Cannon TD, Glahn DC, Kim J, Van Erp TG, Karlsgodt K, Cohen MS, et al. (2005): Dorsolateral prefrontal cortex activity during maintenance and manipulation of information in working memory in patients with schizophrenia. Arch Gen Psychiatry 62:1071–1080.
- 33. Bush G, Luu P, Posner MI (2000): Cognitive and emotional influences in anterior cingulate cortex. *Trends Cogn Sci* 4:215–222.
- Baiano M, David A, Versace A, Churchill R, Balestrieri M, Brambilla P (2007): Anterior cingulate volumes in schizophrenia: A systematic review and a meta-analysis of MRI studies. Schizophr Res 93:1–12.
- Yamada M, Hirao K, Namiki C, Hanakawa T, Fukuyama H, Hayashi T, et al. (2007): Social cognition and frontal lobe pathology in schizophrenia: a voxel-based morphometric study. Neuroimage 35:292–298.
- Giuliani NR, Calhoun VD, Pearlson GD, Francis A, Buchanan RW (2005): Voxel-based morphometry versus region of interest: A comparison of two methods for analyzing gray matter differences in schizophrenia. Schizophr Res 74:135–147.
- Ha TH, Youn T, Ha KS, Rho KS, Lee JM, Kim IY, et al. (2004): Gray matter abnormalities in paranoid schizophrenia and their clinical correlations. Psychiatry Res 132:251–260.
- 38. Salgado-Pineda P, Baeza I, Perez-Gomez M, Vendrell P, Junque C, Bargallo N, et al. (2003): Sustained attention impairment correlates to gray matter decreases in first episode neuroleptic-naive schizophrenic patients. *Neuroimage* 19:365–375.
- Drevets WC, Price JL, Simpson JR Jr, Todd RD, Reich T, Vannier M, et al. (1997): Subgenual prefrontal cortex abnormalities in mood disorders. Nature 386:824–827.
- Gur RE, Kohler CG, Ragland JD, Siegel SJ, Lesko K, Bilker WB, et al. (2006): Flat affect in schizophrenia: Relation to emotion processing and neurocognitive measures. Schizophr Bull 32:279 –287.
- Kohler C, Gur RC, Swanson CL, Petty R, Gur RE (1998): Depression in schizophrenia: I. Association with neuropsychological deficits. *Biol Psy*chiatry 43:165–172.
- 42. Kohler C, Swanson CL, Gur RC, Mozley LH, Gur RE (1998): Depression in schizophrenia: II. MRI and PET findings. *Biol Psychiatry* 43:173–180.
- 43. Sigmundsson T, Suckling J, Maier M, Williams S, Bullmore E, Greenwood K, et al. (2001): Structural abnormalities in frontal, temporal, and limbic regions and interconnecting white matter tracts in schizophrenic patients with prominent negative symptoms. Am J Psychiatry 158: 234–243.
- 44. Lang DJ, Kopala LC, Vandorpe RA, Rui Q, Smith GN, Goghari VM, et al. (2004): Reduced basal ganglia volumes after switching to olanzapine in chronically treated patients with schizophrenia. Am J Psychiatry 161: 1829–1836.
- Deshmukh A, Rosenbloom MJ, De Rosa E, Sullivan EV, Pfefferbaum A (2005): Regional striatal volume abnormalities in schizophrenia: Effects of comorbidity for alcoholism, recency of alcoholic drinking, and antipsychotic medication type. Schizophr Res 79:189 –200.
- Okugawa G, Nobuhara K, Takase K, Saito Y, Yoshimura M, Kinoshita T (2007): Olanzapine increases grey and white matter volumes in the caudate nucleus of patients with schizophrenia. *Neuropsychobiology* 55:43–46.
- 47. Glenthoj A, Glenthoj BY, Mackeprang T, Pagsberg AK, Hemmingsen RP, Jernigan TL, et al. (2007): Basal ganglia volumes in drug-naive first-episode schizophrenia patients before and after short-term treatment with either a typical or an atypical antipsychotic drug. Psychiatry Res 154:199–208.
- Kubicki M, Shenton ME, Salisbury DF, Hirayasu Y, Kasai K, Kikinis R, et al. (2002): Voxel-based morphometric analysis of gray matter in first episode schizophrenia. Neuroimage 17:1711–1719.
- Keller SS, Mackay CE, Barrick TR, Wieshmann UC, Howard MA, Roberts N (2002): Voxel-based morphometric comparison of hippocampal and extrahippocampal abnormalities in patients with left and right hippocampal atrophy. *Neuroimage* 16:23–31.
- Tisserand DJ, Pruessner JC, Sanz Arigita EJ, van Boxtel MP, Evans AC, Jolles J, et al. (2002): Regional frontal cortical volumes decrease differentially in aging: An MRI study to compare volumetric approaches and voxel-based morphometry. Neuroimage 17:657–669.
- 51. Bookstein FL (2001): "Voxel-based morphometry" should not be used with imperfectly registered images. *Neuroimage* 14:1454–1462.
- 52. Davatzikos C (2004): Why voxel-based morphometric analysis should be used with great caution when characterizing group differences. *Neuroimage* 23:17–20.

- Salmond CH, Ashburner J, Vargha-Khadem F, Connelly A, Gadian DG, Friston KJ (2002): Distributional assumptions in voxel-based morphometry. *Neuroimage* 17:1027–1030.
- 54. Hulshoff Pol HE, Schnack HG, Mandl RC, van Haren NE, Koning H, Collins DL, et al. (2001): Focal gray matter density changes in schizophrenia. Arch Gen Psychiatry 58:1118–1125.
- Ananth H, Popescu I, Critchley HD, Good CD, Frackowiak RS, Dolan RJ (2002): Cortical and subcortical gray matter abnormalities in schizophrenia determined through structural magnetic resonance imaging with optimized volumetric voxel-based morphometry. Am J Psychiatry 159:1497–1505.
- Antonova E, Kumari V, Morris R, Halari R, Anilkumar A, Mehrotra R, et al. (2005): The relationship of structural alterations to cognitive deficits in schizophrenia: a voxel-based morphometry study. *Biol Psychiatry* 58: 457–467.
- 57. Bassitt DP, Neto MR, de Castro CC, Busatto GF (2007): Insight and regional brain volumes in schizophrenia. *Eur Arch Psychiatry Clin Neurosci* 257:58–62.
- 58. Chua SE, Cheung C, Cheung V, Tsang JT, Chen EY, Wong JC, et al. (2007): Cerebral grey, white matter and csf in never-medicated, first-episode schizophrenia. Schizophr Res 89:12–21.
- 59. Garcia-Marti G, Aguilar EJ, Lull JJ, Marti-Bonmati L, Escarti MJ, Manjon JV, et al. (2007): Schizophrenia with auditory hallucinations: A voxel-based morphometry study. *Prog Neuropsychopharmacol Biol Psychiatry*.
- Giuliani NR, Calhoun VD, Pearlson GD, Francis A, Buchanan RW (2005): Voxel-based morphometry versus region of interest: a comparison of two methods for analyzing gray matter differences in schizophrenia. Schizophr Res 74:135–147.
- 61. Ha TH, Youn T, Ha KS, Rho KS, Lee JM, Kim IY, et al. (2004): Gray matter abnormalities in paranoid schizophrenia and their clinical correlations. *Psychiatry Res* 132:251–260.
- 62. Honea RA, Meyer-Lindenberg A, Hobbs KB, Pezawas L, Mattay VS, Egan MF, et al. (2007): Is Gray Matter Volume an Intermediate Phenotype for Schizophrenia? A Voxel-Based Morphometry Study of Patients with Schizophrenia and Their Healthy Siblings. *Biol Psychiatry*.
- 63. Hulshoff Pol HE, Schnack HG, Mandl RC, van Haren NE, Koning H, Collins DL, et al. (2001): Focal gray matter density changes in schizophrenia. Arch Gen Psychiatry 58:1118–1125.
- 64. Jayakumar PN, Venkatasubramanian G, Gangadhar BN, Janakiramaiah N, Keshavan MS (2005): Optimized voxel-based morphometry of gray matter volume in first-episode, antipsychotic-naive schizophrenia. Prog Neuropsychopharmacol Biol Psychiatry 29:587–591.
- Job DE, Whalley HC, McConnell S, Glabus M, Johnstone EC, Lawrie SM (2002): Structural gray matter differences between first-episode schizophrenics and normal controls using voxel-based morphometry. *Neuro-image* 17:880 – 889.
- Kasparek T, Prikryl R, Mikl M, Schwarz D, Ceskova E, Krupa P (2007): Prefrontal but not temporal grey matter changes in males with first-episode schizophrenia. *Prog Neuropsychopharmacol Biol Psychiatry* 31: 151–157.
- Kawasaki Y, Suzuki M, Kherif F, Takahashi T, Zhou SY, Nakamura K, et al. (2007): Multivariate voxel-based morphometry successfully differentiates schizophrenia patients from healthy controls. Neuroimage 34:235– 242.
- 68. Kawasaki Y, Suzuki M, Nohara S, Hagino H, Takahashi T, Matsui M, et al. (2004): Structural brain differences in patients with schizophrenia and schizotypal disorder demonstrated by voxel-based morphometry. Eur Arch Psychiatry Clin Neurosci 254:406–414.
- Kubicki M, Shenton ME, Salisbury DF, Hirayasu Y, Kasai K, Kikinis R, et al. (2002): Voxel-based morphometric analysis of gray matter in first episode schizophrenia. Neuroimage 17:1711–1719.
- Marcelis M, Suckling J, Woodruff P, Hofman P, Bullmore E, van Os J (2003): Searching for a structural endophenotype in psychosis using computational morphometry. *Psychiatry Res* 122:153–167.
- 71. McIntosh AM, Job DE, Moorhead TW, Harrison LK, Forrester K, Lawrie SM, et al. (2004): Voxel-based morphometry of patients with schizophrenia or bipolar disorder and their unaffected relatives. *Biol Psychiatry* 56:544–552.
- Moorhead TW, Job DE, Whalley HC, Sanderson TL, Johnstone EC, Lawrie SM (2004): Voxel-based morphometry of comorbid schizophrenia and learning disability: analyses in normalized and native spaces using parametric and nonparametric statistical methods. *Neuroimage* 22: 188–202.

- 73. Neckelmann G, Specht K, Lund A, Ersland L, Smievoll AI, Neckelmann D, et al. (2006): Mr morphometry analysis of grey matter volume reduction in schizophrenia: association with hallucinations. Int J Neurosci 116:9-23.
- 74. Ohnishi T, Hashimoto R, Mori T, Nemoto K, Moriguchi Y, Iida H, et al. (2006): The association between the Val158Met polymorphism of the catechol-O-methyl transferase gene and morphological abnormalities of the brain in chronic schizophrenia. Brain 129:399 – 410.
- 75. Paillere-Martinot M, Caclin A, Artiges E, Poline JB, Joliot M, Mallet L, et al. (2001): Cerebral gray and white matter reductions and clinical correlates in patients with early onset schizophrenia. Schizophr Res 50:19-26.
- 76. Salgado-Pineda P, Baeza I, Perez-Gomez M, Vendrell P, Junque C, Bargallo N, et al. (2003): Sustained attention impairment correlates to gray matter decreases in first episode neuroleptic-naive schizophrenic patients. Neuroimage 19:365-375.
- 77. Salgado-Pineda P. Jungue C. Vendrell P. Baeza I. Bargallo N. Falcon C. et al. (2004): Decreased cerebral activation during CPT performance: structural and functional deficits in schizophrenic patients. Neuroimage 21: 840 - 847.
- 78. Shapleske J, Rossell SL, Chitnis XA, Suckling J, Simmons A, Bullmore ET, et al. (2002): A computational morphometric MRI study of schizophrenia: effects of hallucinations. Cereb Cortex 12:1331-1341.
- 79. Sigmundsson T, Suckling J, Maier M, Williams S, Bullmore E, Greenwood K, et al. (2001): Structural abnormalities in frontal, temporal, and limbic

- regions and interconnecting white matter tracts in schizophrenic patients with prominent negative symptoms. Am J Psychiatry 158:234-243.
- 80. Suzuki M, Nohara S, Hagino H, Kurokawa K, Yotsutsuji T, Kawasaki Y, et al. (2002): Regional changes in brain gray and white matter in patients with schizophrenia demonstrated with voxel-based analysis of MRI. Schizophr Res 55:41-54.
- 81. Whitford TJ, Farrow TF, Gomes L, Brennan J, Harris AW, Williams LM (2005): Grey matter deficits and symptom profile in first episode schizophrenia. Psychiatry Res 139:229-238.
- 82. Whitford TJ, Grieve SM, Farrow TF, Gomes L, Brennan J, Harris AW, et al. (2006): Progressive grey matter atrophy over the first 2-3 years of illness in first-episode schizophrenia: a tensor-based morphometry study. Neuroimage 32:511-519.
- 83. Wilke M, Kaufmann C, Grabner A, Putz B, Wetter TC, Auer DP (2001): Gray matter-changes and correlates of disease severity in schizophrenia: a statistical parametric mapping study. Neuroimage 13:814-824.
- Wright IC, Ellison ZR, Sharma T, Friston KJ, Murray RM, McGuire PK (1999): Mapping of grey matter changes in schizophrenia. Schizophr Res 35:1-14.
- 85. Yamada M, Hirao K, Namiki C, Hanakawa T, Fukuyama H, Hayashi T, et al. (2007): Social cognition and frontal lobe pathology in schizophrenia: a voxel-based morphometric study. Neuroimage 35:292–298.